جامعة 21 سبتمبر للعلوم الطبية والتطبيقية
كلية / الطب البشري
الدفعة / الأولى
المجموعة / B3
القسم / العيون (عملي)

تدوين محاضرة / Miscellaneous (عملي)
للدكتور / محسن شلفيط
تدوين وإعداد / محمد صالح العضلعي

الممسوحة ضوئيا بـ CamScanner

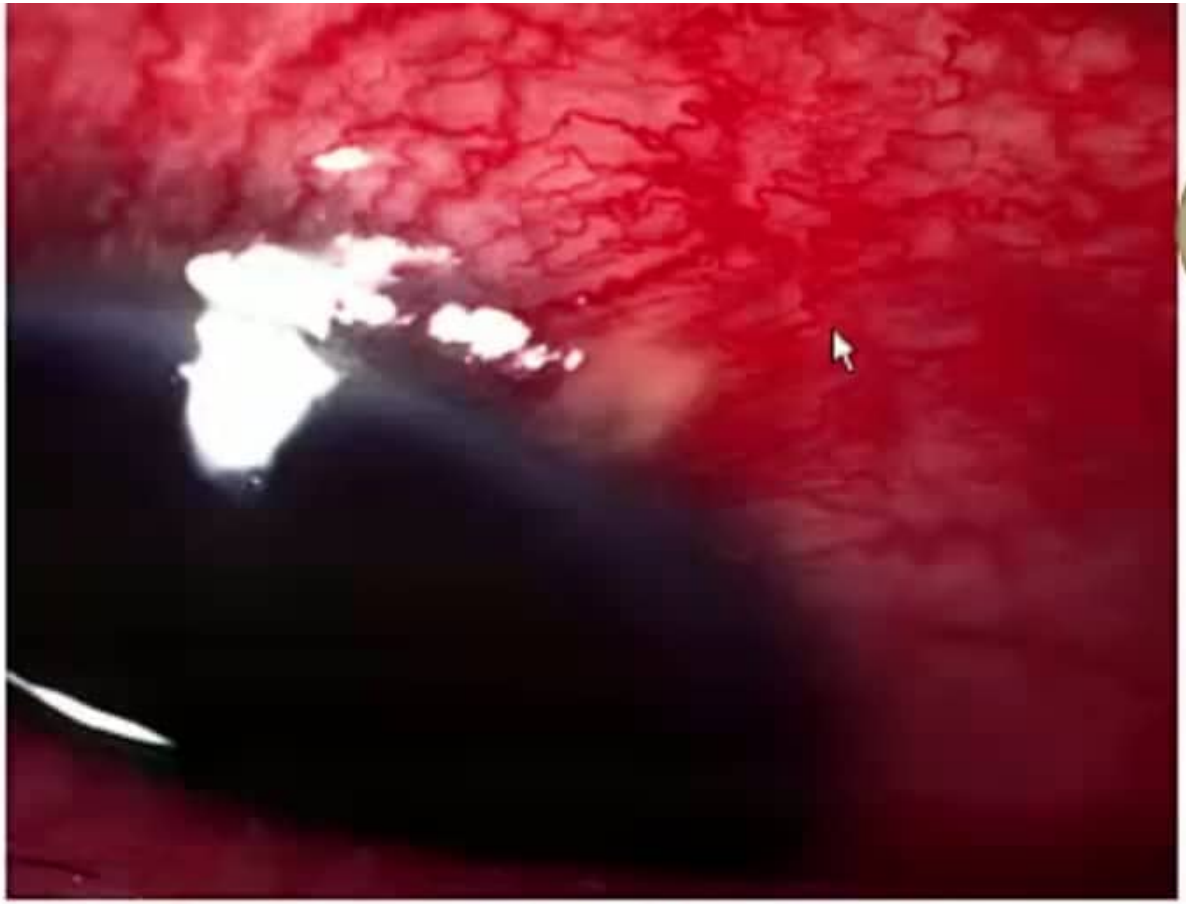

1

❖What is the D/D of red eye ?

الممسوحة ضوئيا بـ CamScanner

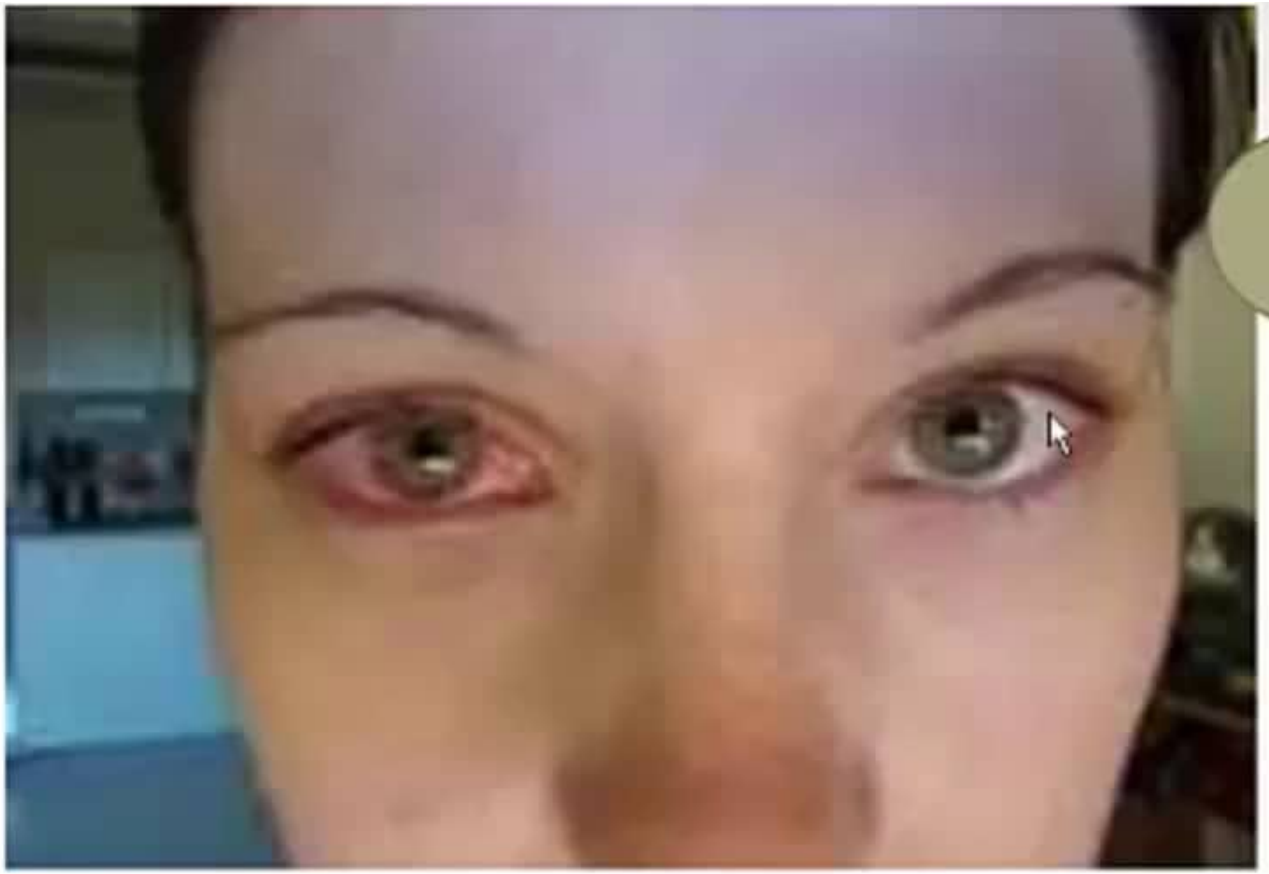

2

- What do you call this condition?
- Mention 3 common causes?

الممسوحة ضوئيا بـ CamScanner

- What is your diagnosis?
- What are the possible complications?

الممسوحة ضوئيا بـ CamScanner

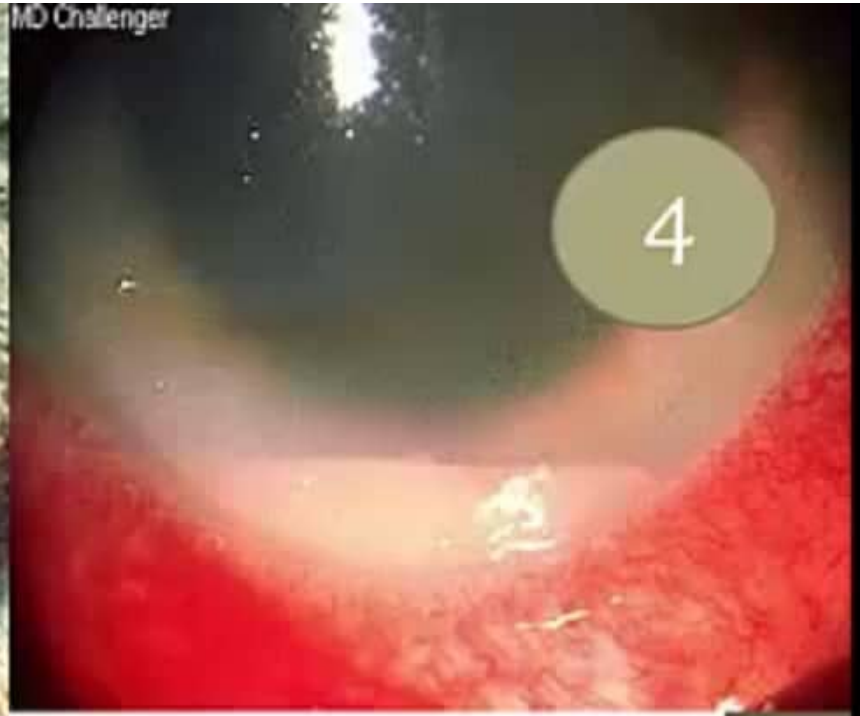

These are examples of abnormal content in The anterior chamber

- **Mention two more**

الممسوحة ضوئيا بـ CamScanner

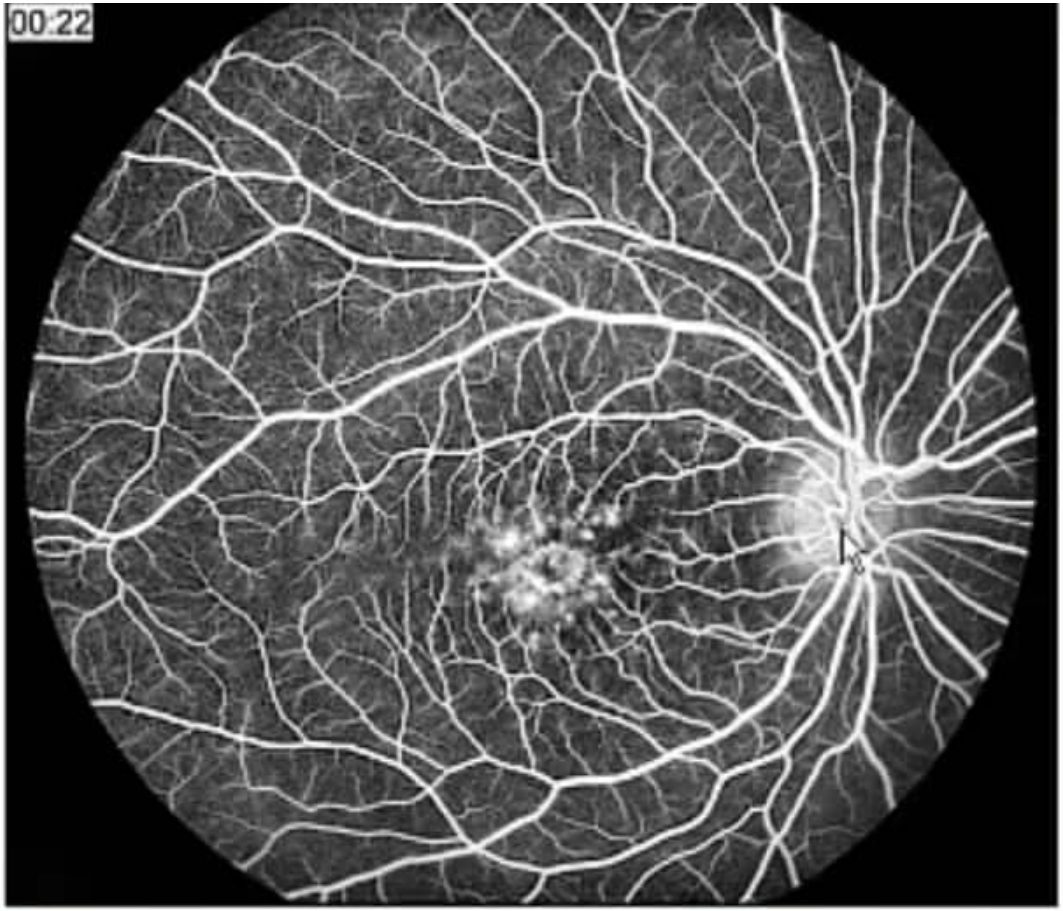

5

- What is the name of this Test?
- Mention 3 uses ?

الممسوحة ضوئيا بـ CamScanner

6

❖What kind of stain used in this eye ?

الممسوحة ضوئيا بـ CamScanner

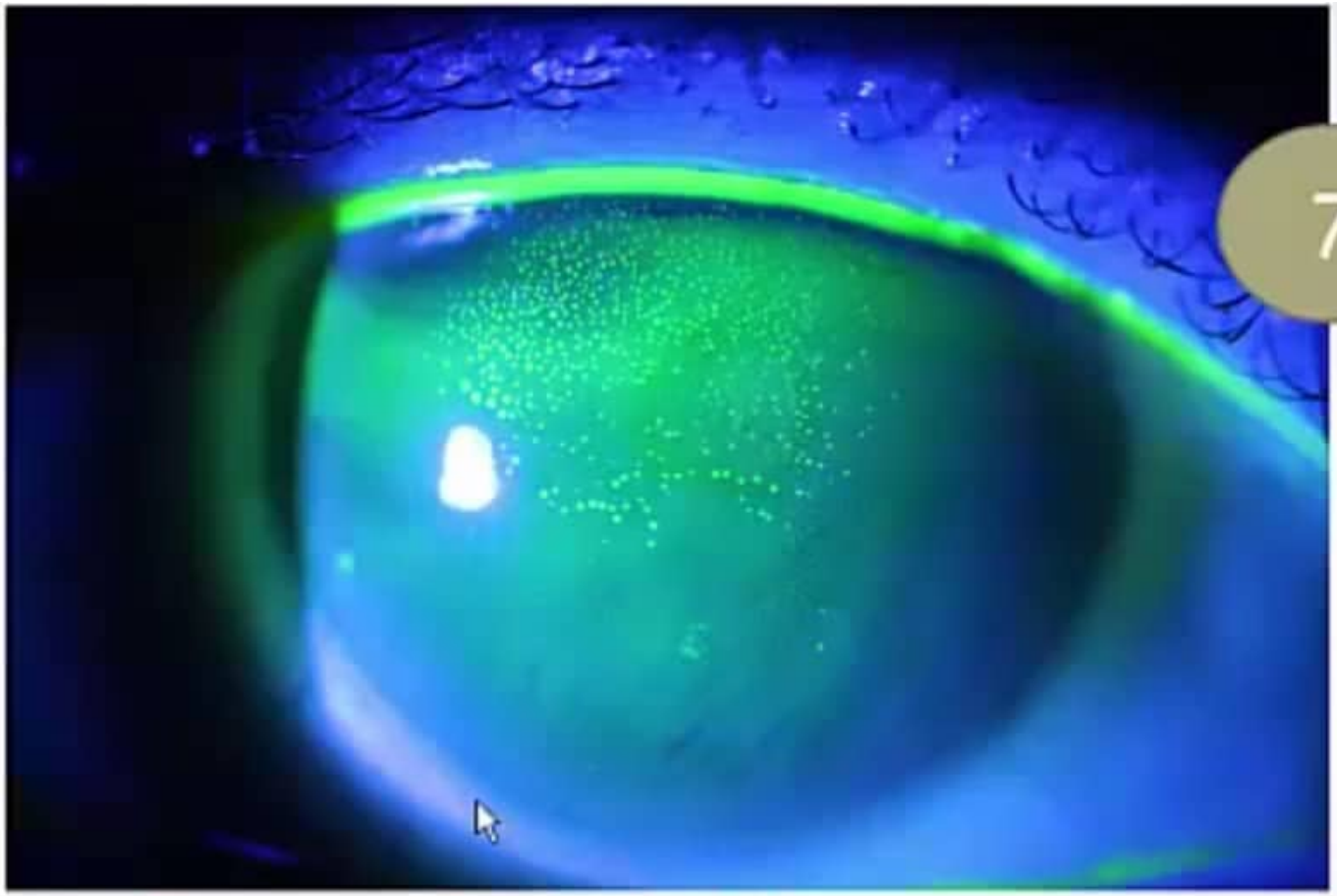

7

- What type of stain is this?
- Mention other 4 uses in ophthalmology?

الممسوحة ضوئيا بـ CamScanner

8

- What is the action of this drug.
- Mention 3 uses of this drug?

الممسوحة ضوئيا بـ CamScanner

❖This test is used for assessment of .....

الممسوحة ضوئيا بـ CamScanner

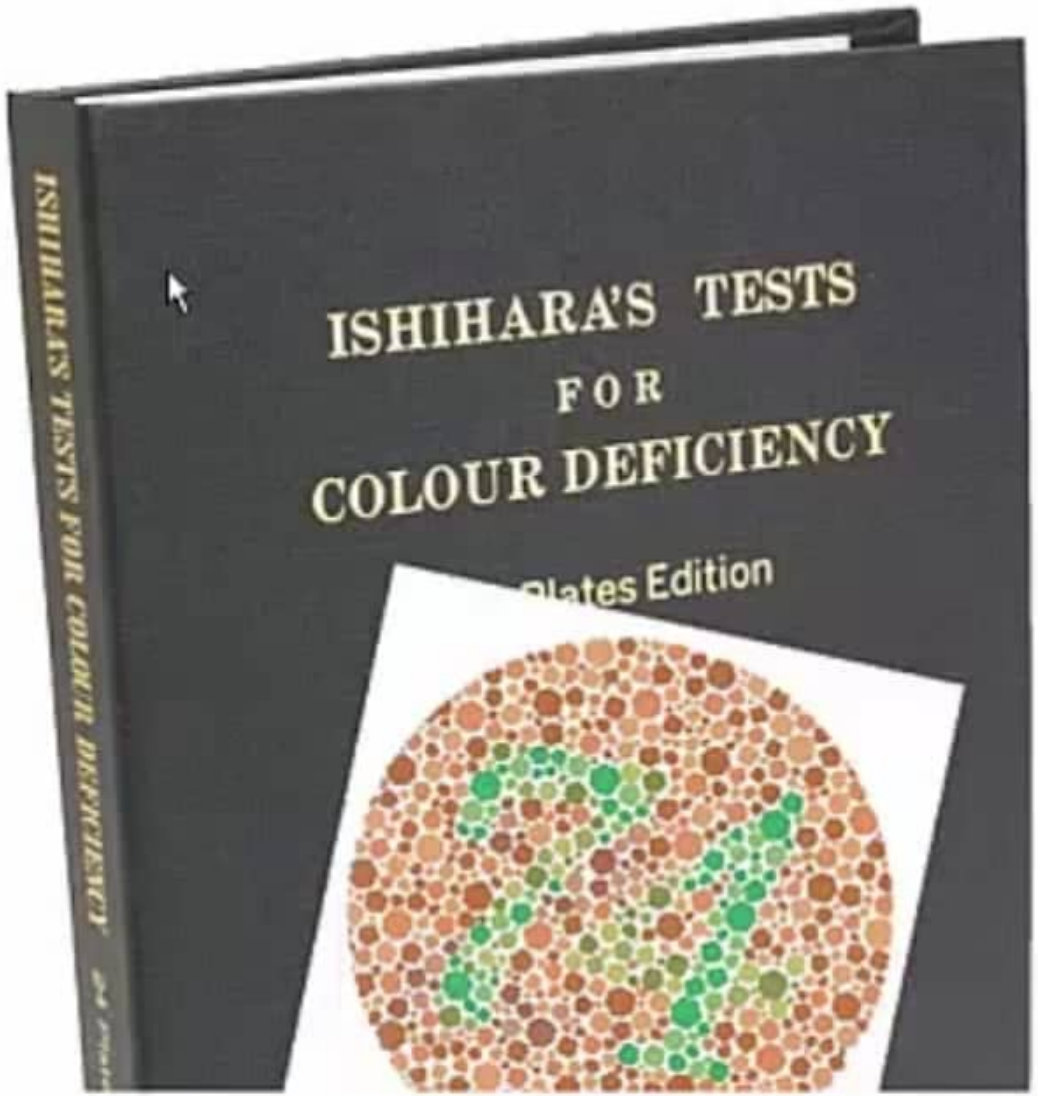

الممسوحة ضوئيا بـ CamScanner

10

Certain drugs may affect colour vision

❖ **Mention one of them .**

الممسوحة ضوئيا بـ CamScanner

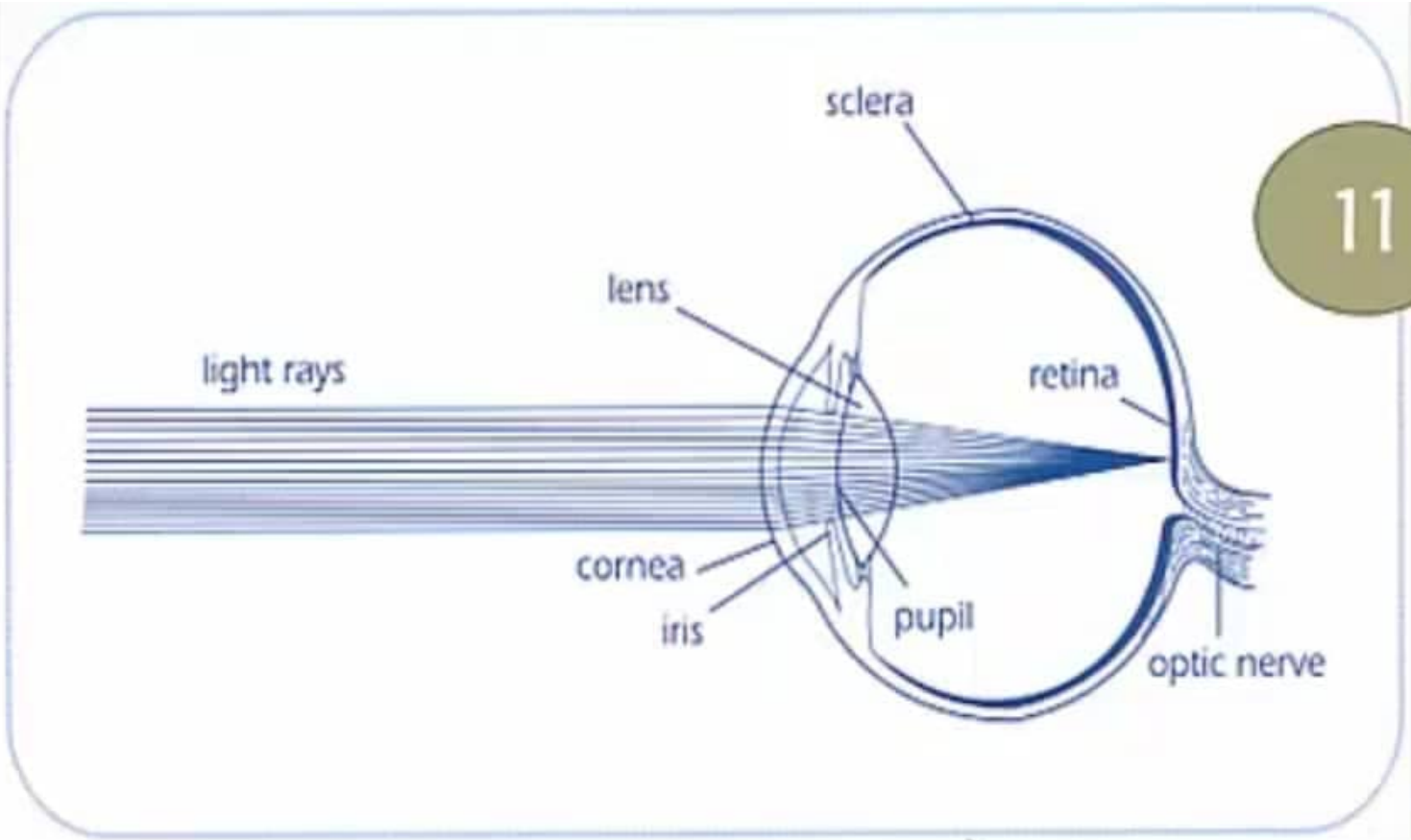

11

❖**What is the axial length of an average normal eye?**

الممسوحة ضوئيا بـ CamScanner

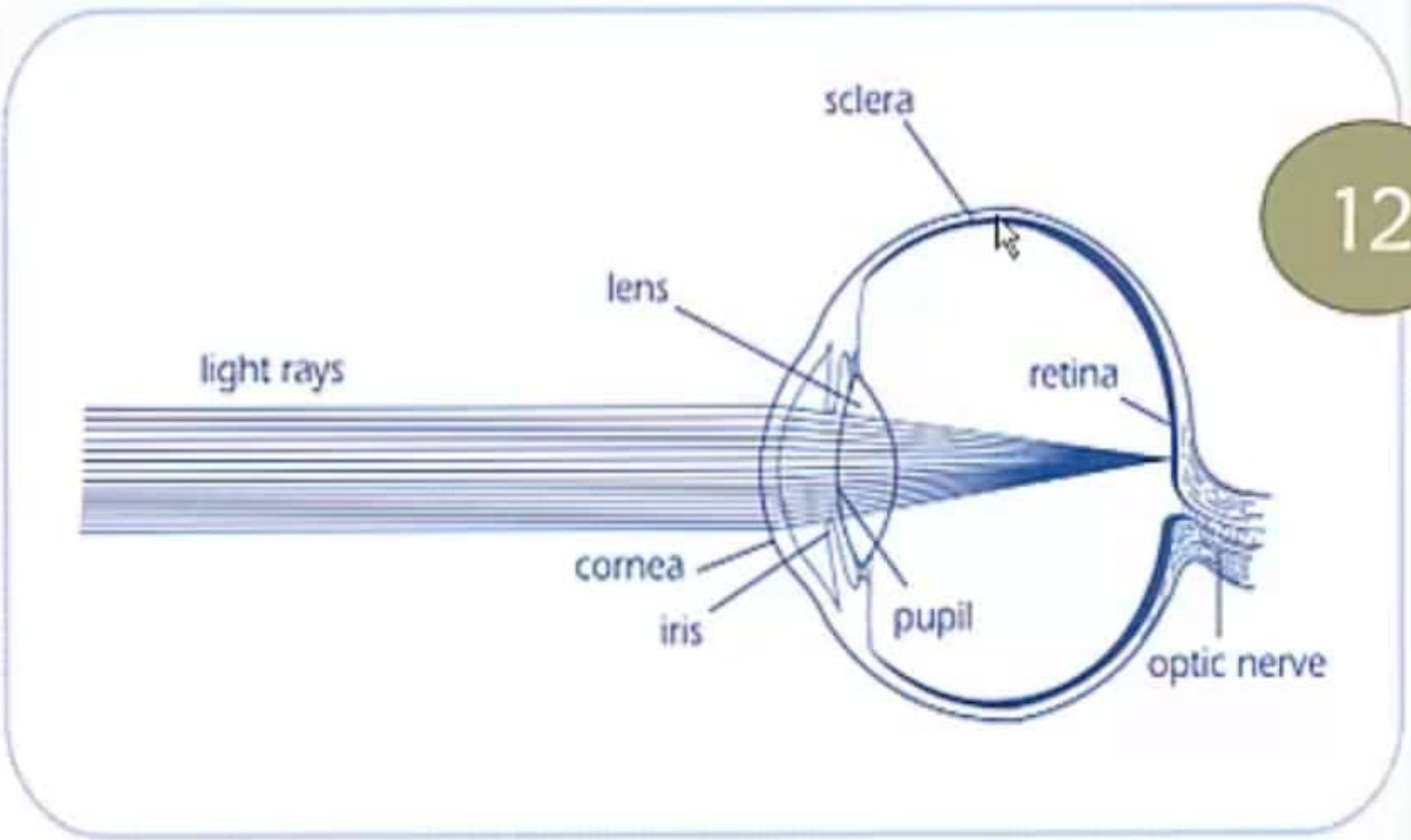

12

❖**What is the Horizontal length of an average normal eye?**

الممسوحة ضوئيا بـ CamScanner

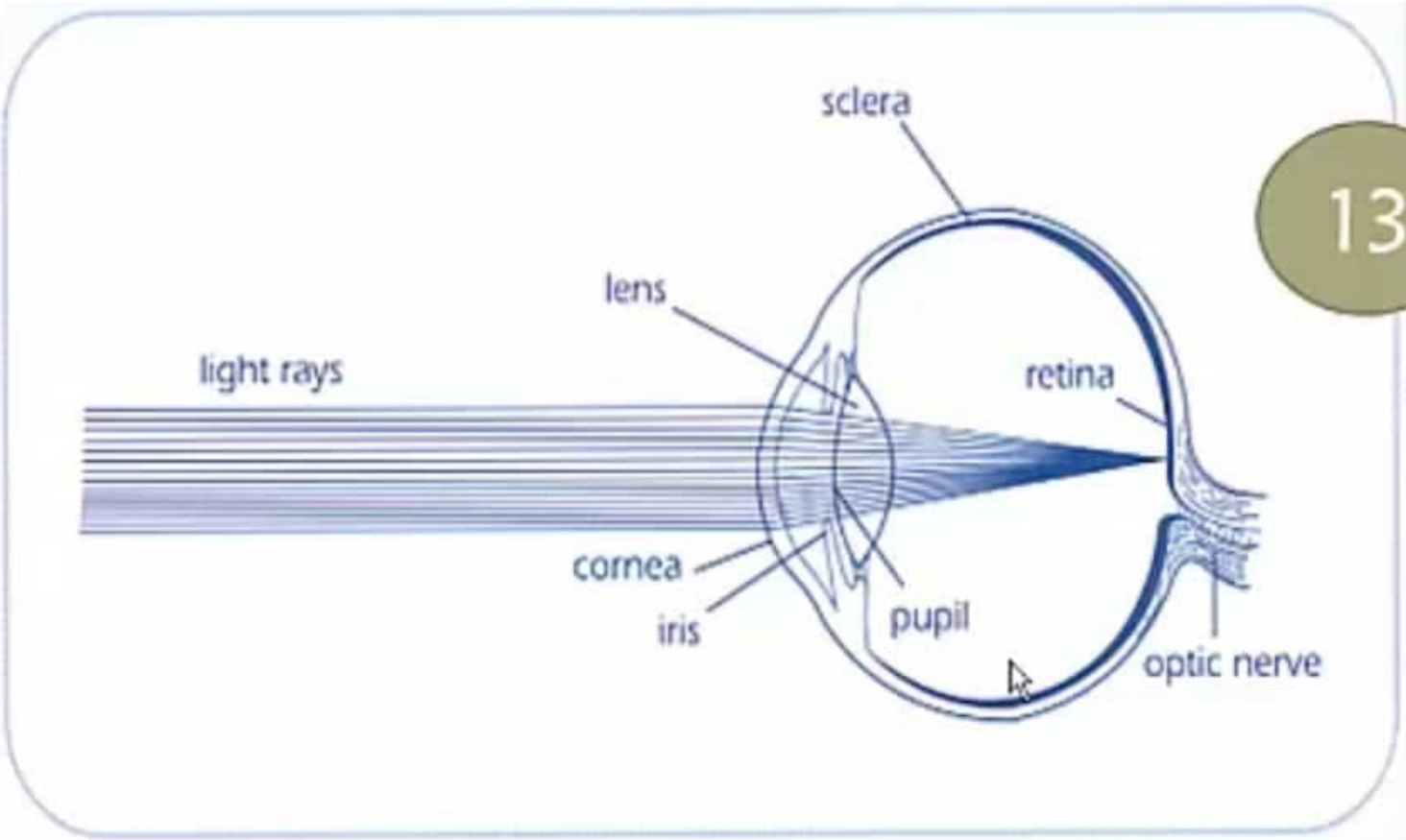

❖**What is the Vertical length of an average normal eye?**

الممسوحة ضوئيا بـ CamScanner

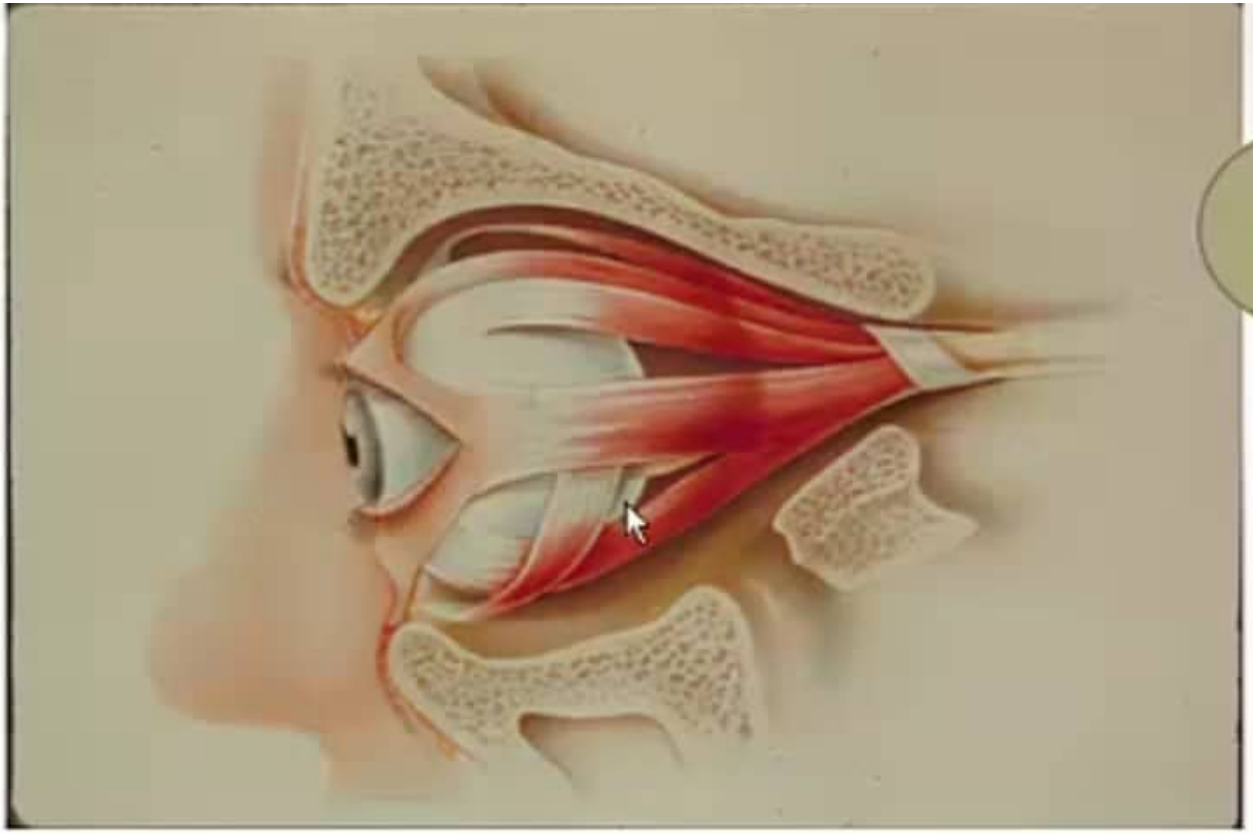

14

- Causes of binocular diplopia ?
- Causes of Uniocular diplopia ?

الممسوحة ضوئيا بـ CamScanner

15

- What are the leading causes of blindness in our country ?

الممسوحة ضوئيا بـ CamScanner

16

- Causes of deep A/C?
- Causes of shallow A/C?

الممسوحة ضوئيا بـ CamScanner

موضوع الدرس : Miscellaneous (متفرقات) اليوم :

التاريخ : / / ٢٠ م الموافق : / / ١٤ هـ

1. ① Conjunctivitis ② Keratitis ③ anterior Uveitis ④ Acute Congestive glaucoma ⑤ Orbital Cellulitis ⑥ endophthalmitis

2. Red eye
   - ① Anterior Uveitis ② Keratitis ③ Acute Congestive glaucoma.

3. Marfan Syndrom
   - ① Congental heart disease ② lens displacement ③ Catract ④ glaucoma

4. ① hypopion ② hyphaemia ③ IOL

5. Folurcen angiography
   - ① detect leakage and occulosion of blood vessles of retina and choroid
   ② DM Diabetic neropathy ③ HTN neropathy

6. Rose bengal stain

7. Folurcen Stain
   - ① to detect Corneal ulcer

D.T.H

الواجب :

الممسوحة ضوئيا بـ CamScanner

(2) to ~~dicate~~ detect occulsion, leakge of blood vessles

(3) Measure to increase intraocular prssure.

(4) to detect dry eye.

(8) • local anasthesia.

•in chemical injery

(2) in remove of stech in Catract Surgery.

(3) Local anasthesia in Catract Surgery

(9) • Color Vision

(10) • Digoxin , Antimalaria drugs

(11) • 24 mm

(12) • ~~23,5 mm~~ 23,5 mm

(13) • 23 mm

(14) • Causes of binocular diplopia :-

(1) Paralytic squint

(2) Mysthenia graves

الممسوحة ضوئيا بـ CamScanner

③ blow out fracture

• Cause of uniocular diplopia?

① Catract
② Irioclalysis
③ Polycoria
④ Large pripheral iriclectomy
⑤ Sublexution in Cross of pupil.

15 ① Catract
② glaucoma
③ DM
④ Trachoma

16 • Cause of deep Anterior chamber :-
① hyper~~metropic~~ mature Catract
② Aphikia
③ posterio dislocation of lens
④ high Myopia ⑤ keratoconus ⑥ buphthalmos
⑦ kertectasia ⑧ ~~Hypo~~

• Cause of shallow anterior chambur.
① High hypermetropia ② Congestive glaucoma
③ intumescent Catract.

D.T.H

الممسوحة ضوئيا بـ CamScanner